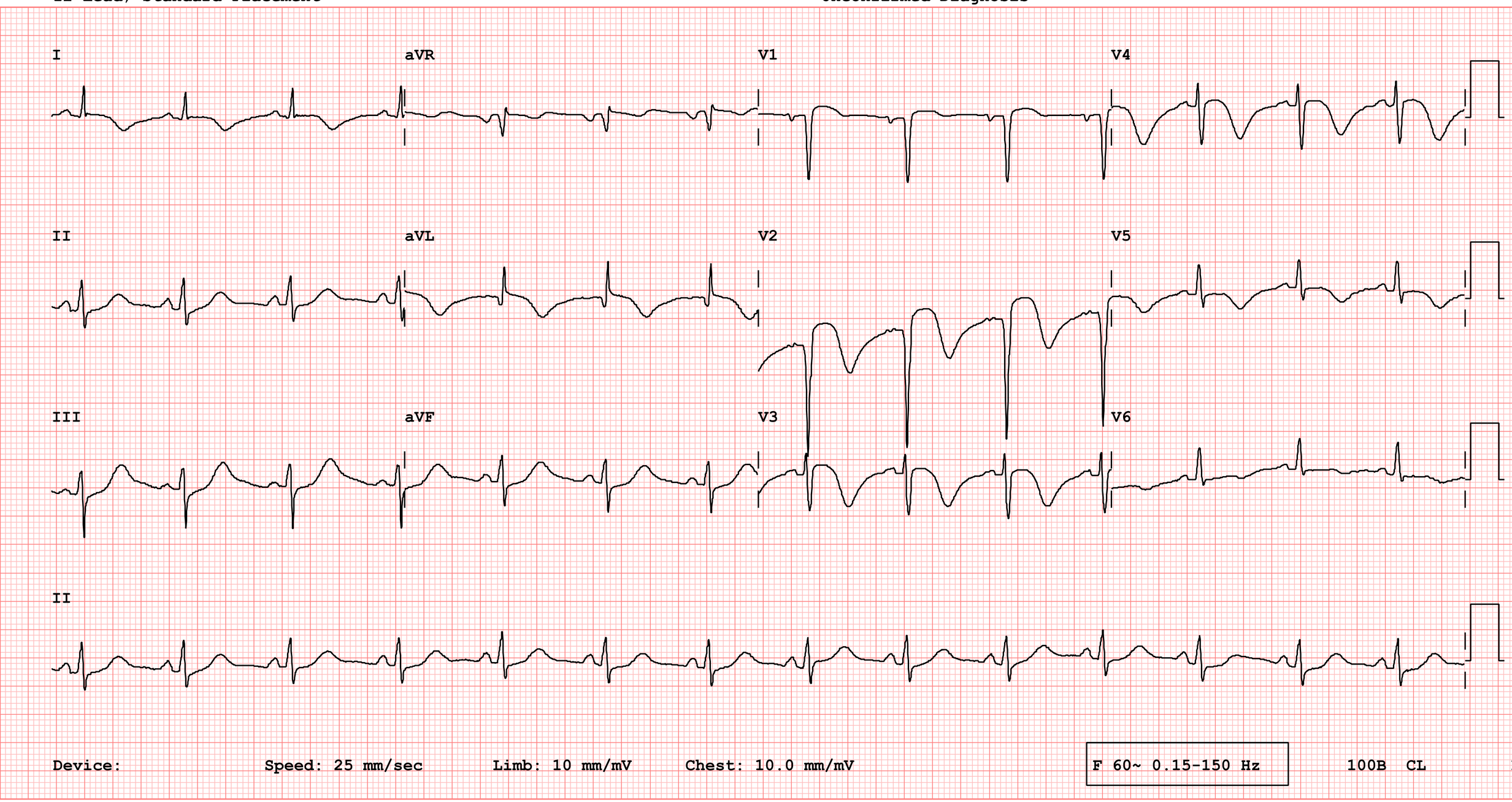
ETTEBOINA KANAKAIAH 21/07/2022 17:20:37

50 Years Male SRINIVASA HEART CENTRE,HNK,WGL.

Rate	84	. SINUS RHYTHM.....normal P axis, V-rate 50- 99
RR	714	. PROBABLE ANTEROSEPTAL INFARCT, RECENT.....Q, ST>0.15mV, T neg, V1-V2
PR	135	. LATERAL LEADS ARE ALSO INVOLVED.....lat Q or ST-T abnormalities
QRSD	80	. PROLONGED QT INTERVAL.....QTc >500mS
QT	493	. BASELINE WANDER IN LEAD(S) V2
QTcB	583	
QTcF	552	
--AXIS--		
P	53	
QRS	27	
T	116	

- ABNORMAL ECG -

12 Lead; Standard Placement Unconfirmed Diagnosis



Device: Speed: 25 mm/sec Limb: 10 mm/mV Chest: 10.0 mm/mV F 60~ 0.15-150 Hz 100B CL P?